



Contents lists available at ScienceDirect

Journal of Oral and Maxillofacial Surgery, Medicine, and Pathology

journal homepage: www.elsevier.com/locate/jomsmmp

Case report

Synovial chondromatosis of temporomandibular joint spreading into the cranial space

Antonio Romano^a, Carmelo Lo Faro^{a,*}, Giovanni Salzano^a, Giovanni Dell'aversana Orabona^a, Marzia Petrocelli^a, Raffaele Corvino^a, Luigi Angelo Vaira^b, Giorgio Iaconetta^c, Luigi Califano^a

^a Division of Maxillofacial Surgery, Department of Neurosciences, Reproductive and Odontostomatological Sciences, University of Naples "Federico II", Via Pansini 5, 80131 Naples, Italy

^b Operative Unit of Maxillofacial Surgery, University of Sassari, Viale San Pietro 43/b, Sassari, Italy

^c Division of Neurosurgery, University of Salerno, Via Allende, 84081, Baronissi, Salerno, Italy

ARTICLE INFO

Keywords:

Synovial chondromatosis
TMJ
Large synovial joint
Middle cranial fossa
Cranial space

ABSTRACT

Synovial Chondromatosis (SC) of the upper temporomandibular joint (TMJ) compartment spreading into the cranial space is a very rare condition and only 13 cases are described in Literature. The case of a 45-year-old woman with a slight swelling of the right TMJ and opening clicking is presented in this report. Patient orthopantomography showed large calcified masses in the right TMJ space. CT scan and MRI confirmed this finding showing granular masses surrounding the right condylar head spreading into the middle cranial fossa. After biopsy, the lesion was diagnosed as SC, and radical surgical excision was performed. A good functional recovery with no signs of recurrence at 18 months of follow-up was obtained with a good cosmetic result.

An extensive review of the literature has been performed and the results are presented in order to establish a correct diagnostic-therapeutic protocol for these oncologic patients.

1. Introduction

Synovial chondromatosis (SC) is a rare metaplastic disease that usually affects the large synovial joint. It is characterized by the formation of metaplastic cartilage nodules of the mesenchymal remnants, with or without calcification in the synovial membrane or floating free bodies in the synovial fluid inside the articular space [1]. These nodules may present themselves as attached or unattached osteocartilagenous calcified loose bodies within the joint. The three percent of the cases occur in the temporomandibular joint (TMJ) [2]. This disease is considered to be metaplastic and shows no malignant tendencies, but can become locally aggressive, eroding the cranial base and even spread intracranially [3,4]. However, this last condition is very uncommon and only 13 cases are reported in Literature [1,3–13].

SC aetiology and pathogenesis are still unclear. Some authors propose a correlation with traumatic injury of the synovial tissue in the joint space [14], but also a relationship with osteoarthritic processes have been mentioned [15].

Clinical presentation are often not-specific: pain, limitation or deviation of mandibular movements, displacement to the opposite side, inability to close the jaw. This nuanced clinical presentation can be mistaken as caused by mandibular disorders significantly delaying the

correct diagnosis.

A case of SC of the TMJ upper compartment spreading into the middle cranial fossa is presented in this report. Furthermore, an extensive review of the literature has been performed in order to establish a correct diagnostic-therapeutic protocol for these patients.

2. Case report

A 45-year-old Caucasian woman presented to the Naples "Federico II" Maxillo-Facial Surgery Unit with incidental right TMJ accidental mass evidence reported at orthopantomography examination (OPTG).

The patient did not report history of trauma, but presented TMJ disorders since the age of 24, with crepitation and opening clicking. She reported an episode of mandibular luxation at the age of 30.

Accurate anamnesis revealed an episode of limitation of mouth opening, occurred 15 years before, treated with analgesic therapy; patient also described increasing headache while chewing during the last 5 years. Clinical examination showed a slight swelling of the right TMJ and one-sided opening clicking. Initial imaging studies included OPTG and CT scans, followed by magnetic resonance imaging (MRI).

The OPTG revealed radio-opacity in the right TMJ region showing large calcified masses in the right TMJ space (Fig. 1). Axial and coronal

* Corresponding author.

E-mail address: carmelolofaro28@gmail.com (C. Lo Faro).

<https://doi.org/10.1016/j.ajoms.2018.01.006>

Received 17 January 2017; Received in revised form 27 December 2017; Accepted 26 January 2018

2212-5558/ © 2018 Asian Association of Oral and Maxillofacial Surgeons. Published by Elsevier Ltd All rights reserved.

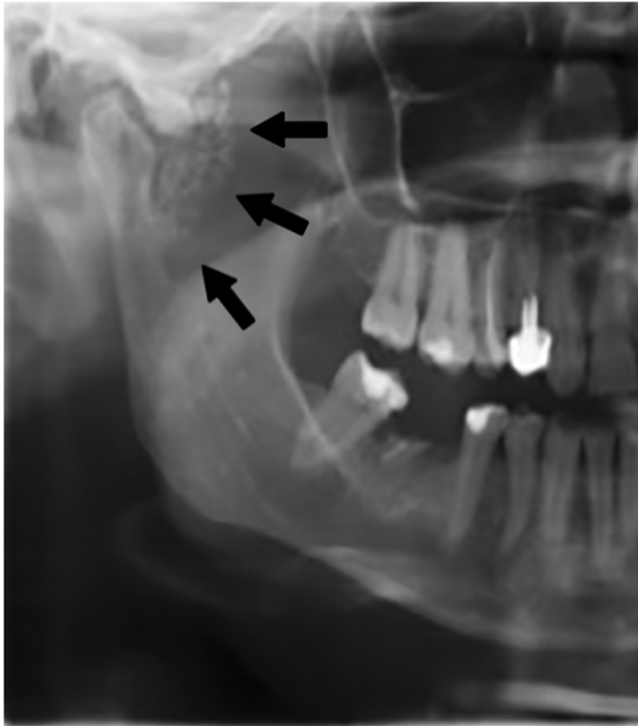

Fig. 1. OPTG shows large calcified masses in the right TMJ space.

CT images showed distinct nodules within an extremely expanded upper joint compartment and also revealed granular masses in the joint space surrounding the right condylar head. CT scan images showed a 39×13 mm mass (Fig. 2) while the MRI images revealed the middle cranial fossa spreading of the mass that appeared in close relation with the extracranial portion of the internal carotid artery canal. An open biopsy of the lesion was performed under general anaesthesia through the Al-Kayat surgical approach to expose the right articular capsule. The capsule was then incised laterally and the upper and the lower compartments of the temporomandibular joint were exposed. The cartilaginous bodies were identified, removed, and sent to the histopathological examination in 10% formalin solution (Fig. 3).

The histological diagnosis was: “joint capsule parts with atypical chondral tissue” confirming the clinical diagnosis (Fig. 4). A radical surgical removal of the synovial chondromatosis of temporomandibular joint was then performed one month after the biopsy.

Surgical approach followed previous access on the right pre-auricular region. The mass and surrounding capsule were completely resected and a revision of cavity was performed through endoscopic assistance using 0° optic and 45° optic. The mass appeared in close contact with extracranial part of the internal carotid artery canal, spreading into the medial cranial fossa without interruption of the cranial dura mater. A CT scan follow-up was performed 6 and 12 months after surgery confirming the lesion radical excision (Fig. 5). Twenty-eight months after surgery, no clinical evidence of recurrence were evident with a satisfactory functional and aesthetic outcome

3. Discussion

SC is a rare proliferative disorder of the synovia that is associated with the formation of metaplastic cartilaginous or osteocartilaginous nodules in the synovial membrane, joints tendons and bursae. This condition was first reported in 1558 by Ambrosio Pare [16], but only in 1933 Axhausen described the first case of synovial chondromatosis affecting the temporomandibular joint [17]. Some authors have reported a female predominance of approximately 2:1, the right side is more often affected. Commonly, only one TMJ is affected but Peng et al. [18]

reported a case of bilateral occurrence of the disease. The age at the diagnosis range from 39 to 55 years though the onset of TMJ SC mostly occurs later than in other joints. Aetiology of SC is not clearly recognized, Martin-Granizo et al. [19] divided SC cases in two categories: primary SC without specific aetiological factors that represent an active cartilaginous metaplasia originating in the synovial membrane, and secondary SC related to previous trauma, repetitive micro-trauma and degenerative arthritis or other arthropathies where a less cellular atypia was found.

The symptoms of TMJ SC are non-specific: pain, swelling, limitation of the movements of the jaw and crepitation or clicking sound when opening the mouth, malocclusion. The presence of cranial nerve dysfunction indicates that the disease has reached an advanced stage. SC may extend from TMJ to the surrounding tissues: parotid gland, middle ear, intra-cranial space. In the case presented in this report, the patient was referred to our institution for an accidental mass reported on the orthopantomography. The referred symptoms were slight swelling of the right TMJ and one-sided clicking sound when opening the mouth.

Diagnosis is based on clinical manifestations, radiological imaging and histological examination. The differential diagnosis included condylar tumors, osteoarthritis, avascular necrosis, osteochondrytis, rheumatoid arthritis and intra-capsular condylar fractures [20–22].

The radiological images (OPTG, CT scan, MRI) show asymmetry of the condylar heads and/or glenoid fossa, a brighter joint space, or a mass in the TMJ compartment.

Most authors report CT and MRI as the most useful imaging techniques for diagnosis and surgical planning. CT scan allows a wider visualization of the joint space clearly showing erosions of the glenoid fossa, bony alterations of the skull base and condyle head and intracranial spreading mass [23,24]. CT scan also shows multiple calcified loose bodies in the joint space which form the basis of Milgram's classification [23–25]. According to Wong et al., [26]. MRI is the gold standard in the case of TMJ SC: through T2-weighted images it is possible to identify fluid and loose body components and detect the extension of the lesion to the dura mater.

In our experience MRI and CT scan images allow a complete and satisfying surgical planning. According to current Literature, we performed an open biopsy to confirm the radiologic diagnosis [27]. The pathological findings showed the cartilaginous nodules embedded within the synovium, and the chondrocytes frequently show moderate to severe atypia, which were compatible with SC.

The histological evidence of SC is a benign chronic inflammation of the synovium with metaplastic activity. In 1977, Milgram [28] described a 3-phase course of SC in the limb joint. The first stage involves metaplastic changes in the synovial membrane without the presence of detached particles, the second stage is characterized by metaplasia of the synovial membrane with the presence of detached particles, and the third stage shows only detached particles, which may vary in diameter from less than 1 mm to 10 mm.

In 1993, Gerard [29] divided SC in 4 stages based on the synovial activity of the disease:

Stage 1: presence of fibrocartilaginous nodules with plenty of ground substance in the synovium.

Stage 2: presence of a very thick synovium with numerous small calcification or ossification cartilaginous nodules.

Stage 3: presence of large ossified nodules.

Stage 4: the synovium is nearly normal or atrophic without any sign of metaplasia.

According to the radiological and histopathological aspects, our patient is classified as a phase III in Milgram's classification, as a stage III in Gerard's classification.

Malignant transformation of SC of the TMJ appears to be very uncommon; some authors reports a relative 5% malignancy risk of SC in large joints, and in the literature only few cases of malignant transformation of SC involving the TMJ have been described [11,30].

According to current scientific Literature, enucleation of the lesion

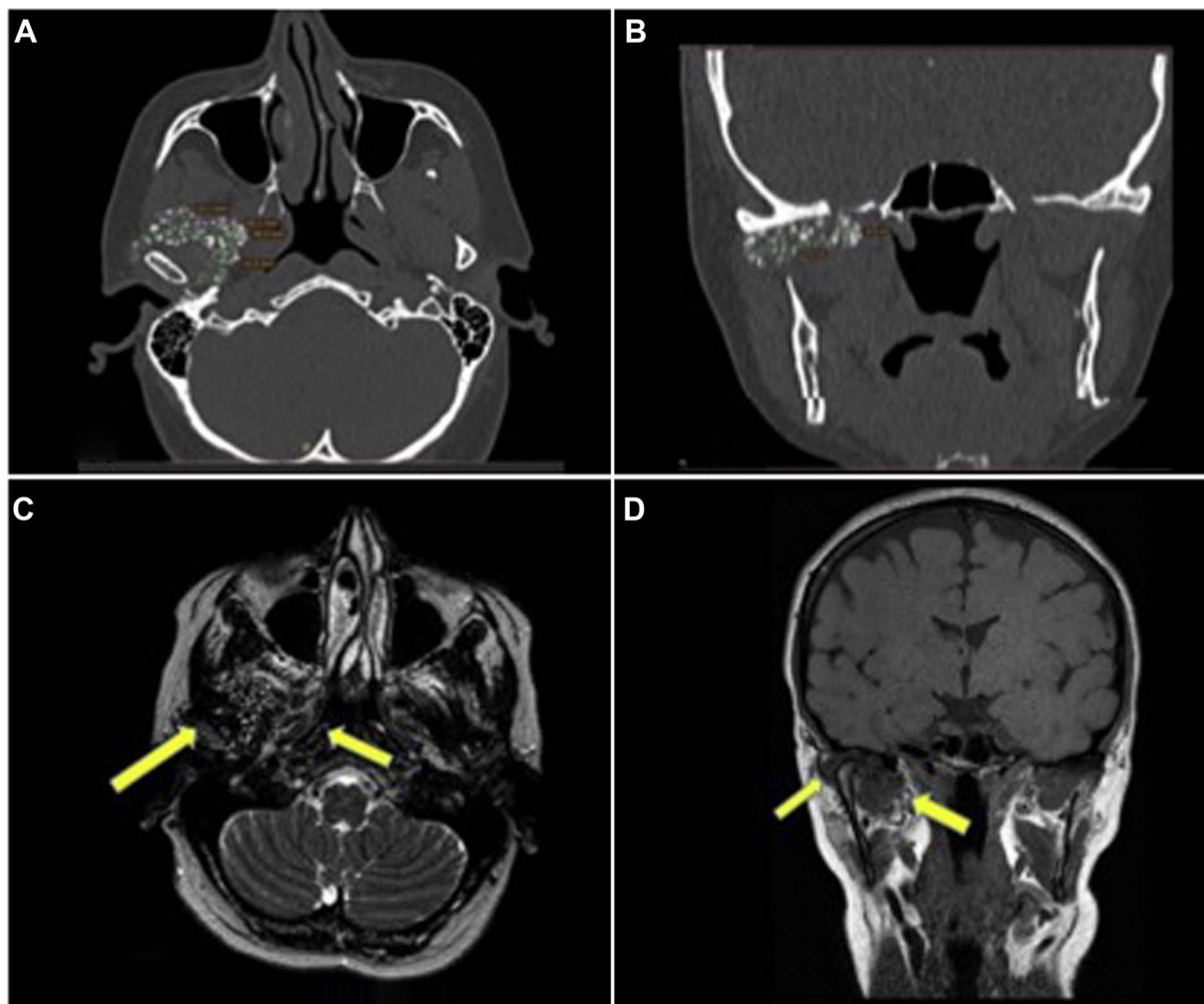

Fig. 2. CT images (A–B) shows a mass of 39 mm in lateral-medial diameter and 13 mm in anterior – posterior diameter. MRI images (C–D) show a spreading mass in the middle cranial fossa with close connection to the extracranial part of the internal carotid artery canal.



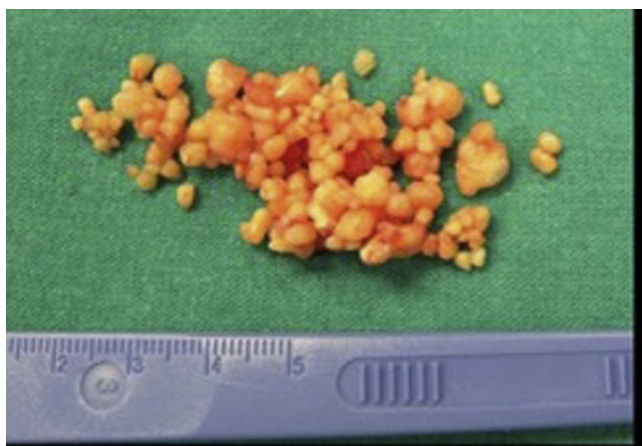

Fig. 3. Macroscopic image of loose bodies excised from the superior TMJ compartment.

and synovectomy were performed after histopathological diagnosis on the biopsy [31–37]. In our case, the advanced status of pathology and its close connection with middle cranial fossa can be explained by the fact that the patient had been treated for TMJ disorders for 15 years without specific radiologic study that would allow diagnosis of the lesion in an early stage of growth, permitting a conservative treatment of the lesion.

The SC is characterized with high growth activity without local aggressivity. In fact, in our case the mass expanded to the skull base but was surrounded by a capsule of synovial connective tissue without dura mater interruption.

The surgical approach we used was the Al-Kayat incision [38] with pre-auricular modification to provide a wide exposure and a good cosmetic result; our surgical procedure was completed with endoscopic device to reach a complete enucleation of the lesion and a fine revision of the cavity. No recurrence has been observed in the current 18-month follow-up period.

4. Conclusions

SC of TMJ is a rare, benign pathology that should be included in the differential diagnosis for patients with a pre-auricular, radiographically heterogeneous mass that seems to affect the TMJ. The clinical symptoms are non-specific and most authors report CT and MRI as the most useful imaging techniques for diagnosis and surgical planning.

A biopsy should be performed to confirm the diagnosis and exclude malignant entities such as a chondrosarcoma. The gold standard procedure for SC of the TMJ is the enucleation of cartilaginous nodules and synovectomy. Al-Kayat incision with pre-auricular modification is a good option to provide a wide exposure and a good cosmetic result.

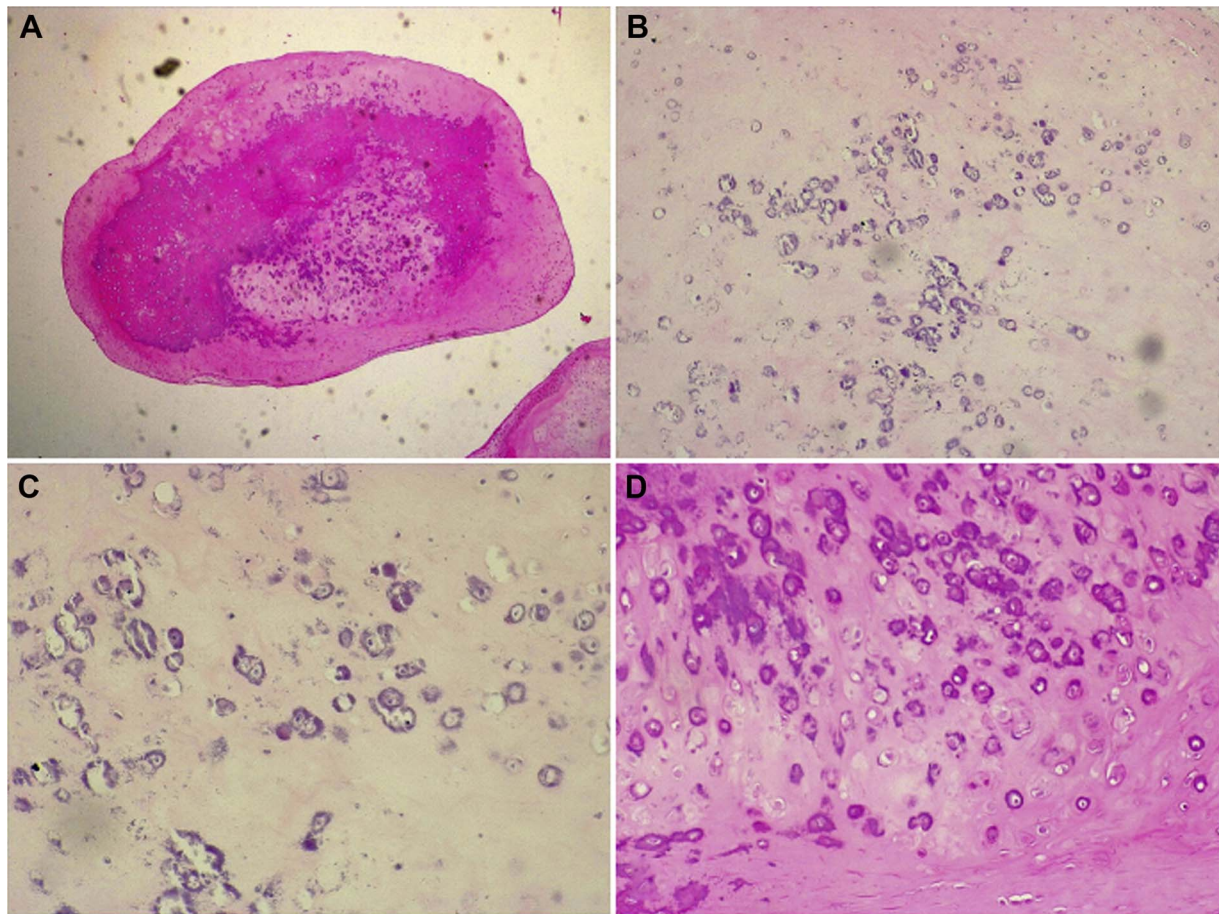

Fig. 4. Histopathologic examination shows the cartilage nodules that may be embedded within the synovium covered by a layer of flattened synovial cells or lie freely within the joint cavity (A, Hematoxylin/Eosin 4x). The lesion shows clusters of chondrocytes separated by solid chondroid matrix (B and C, Hematoxylin/Eosin 10x and 20x). The chondrocytes frequently show moderate-to-severe atypia (D, Hematoxylin/Eosin 20x).

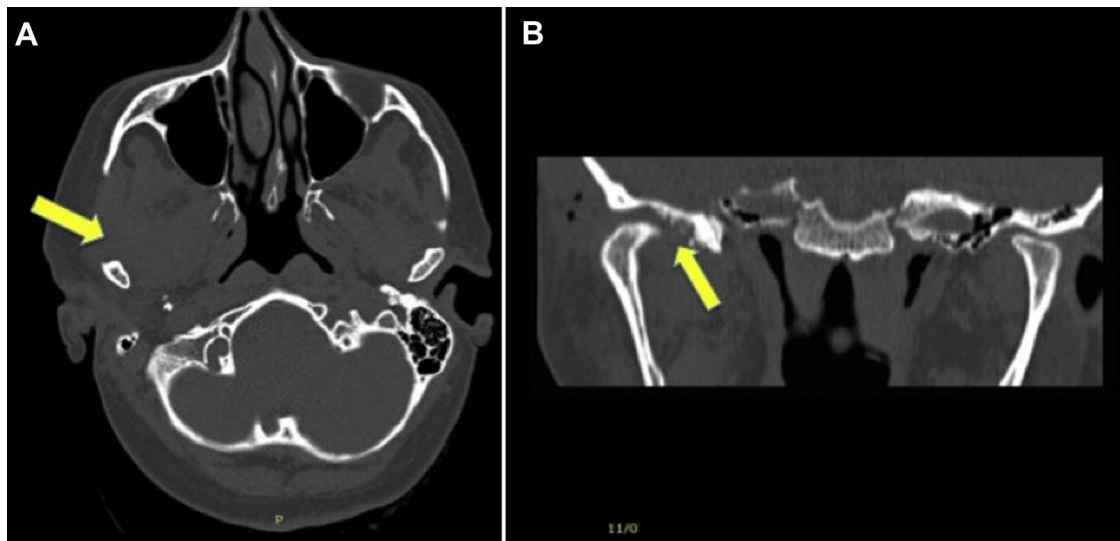

Fig. 5. (A–B) CT axial and coronal views confirm the total removal of the lesion (arrows) with no recurrence after 12 months.

Conflict of interest

The authors declare no conflict of interest.

References

- [1] Chen MJ, Yang C, Zhang XH, Qiu YT. Synovial chondromatosis originally arising in the lower compartment of temporomandibular joint: a case report and literature review. *J Craniomaxillofac Surg* 2011;39: 459-2.
- [2] Hohlweg-Majer B, Metzger MC, Bohm J, Muecke T, Schulze D. Advanced imaging findings and computer-assisted surgery of suspected synovial chondromatosis in the temporomandibular joint. *J Magn Reson Imaging* 2008;28:1251-7.

- [3] Rosati LA, Stevens C. Synovial chondromatosis of the temporomandibular joint presenting as an intracranial mass. *Arch Otolaryngol Head Neck Surg* 1990;116:1334-7.
- [4] Xu WH, Ma XC, Guo CB, Yi B, Bao SD. Synovial chondromatosis of the temporomandibular joint with middle cranial fossa extension. *Int J Oral Maxillofac Surg* 2007;36:652-5.
- [5] Mercuri LG. Synovial chondromatosis of the temporomandibular joint with middle cranial fossa extension. *Int J Oral Maxillofac Surg* 2008;37:684-5.
- [6] Dolan EA, Vogler JB, Angelillo JC. Synovial chondromatosis of the temporomandibular joint diagnosed by magnetic resonance imaging: report of a case. *J Oral Maxillofac Surg* 1989;7:411-3.
- [7] Shibuya T, Kino K, Okada N, Amagasa T. Synovial chondromatosis of the left temporomandibular joint superficially resembling chondrosarcoma. A case report. *Cranio* 2000;18:286-8.
- [8] Kim HG, Park KH, Huh JK, Song YB, Choi HS. Magnetic resonance imaging characteristics of synovial chondromatosis of the temporomandibular joint. *J Orofac Pain* 2002;16: 148-3.
- [9] Quinn P, Stanton D, Foote J. Synovial chondromatosis with intracranial extension. *Oral Surg Oral Med Oral Pathol* 1992;73:398-402.
- [10] Huh JK, Park KH, Lee S, Lee SH, Choi SW. Synovial chondromatosis of the temporomandibular joint with condylar extension. *Oral Surg Oral Med Oral Pathol Oral Radiol Endod* 2006;101:e83-8.
- [11] Karlis V, Glickman RS, Zaslow M. Synovial chondromatosis of the temporomandibular joint with intracranial extension. *Oral Surg Oral Med Oral Pathol Oral Radiol Endod* 1998;86:664-6.
- [12] Khanna JN, Ramaswami R. Synovial chondromatosis of the temporomandibular joint with intracranial extension – report of two cases. *Int J Oral Maxillofac Surg* 2017;46(Dec. (12)):1579-83.
- [13] McCaffery C, Dodd M, Bekiroglu F, Twohig E. Synovial chondromatosis of the temporomandibular joint with extension into the middle cranial fossa and internal carotid canal. *Int J Oral Maxillofac Surg* 2017;46:867-70.
- [14] Zha W, Zhao YF, Liu Y, Jiang L. A case of synovial chondromatosis of the temporomandibular joint secondary to preauricular trauma. *Int J Oral Maxillofac Surg* 2009;38:1212-5.
- [15] Reinisch EI, Feinberg SE, Devaney K. Primary synovial chondromatosis of the temporomandibular joint with suspected traumatic etiology: report of a case. *Int J Oral Maxillofac Surg* 1997;26:419-22.
- [16] Ginaldi S. Computer tomography feature of sinovial osteochondromatosis. *Skeletal Radiol* 1980;5:219-22.
- [17] Axhausen G. Pathologie und therapie des kiefergelenkes. *Fortschr Zahnheil* 1933;9:171-86.
- [18] Peng LW, Yan DM, Wang YG, Li YD. Synovial chondromatosis of the temporomandibular joint: a case report with bilateral occurrence. *J Oral Maxillofac Surg* 2009;67:893-5.
- [19] Martin-Granizo R, Sanchez JJ, Jorquera M, Ortega L. Synovial chondromatosis of the temporomandibular joint: a clinical, radiological and histological study. *Med Oral Patol Oral Cir Bucal* 2005;10:272-6.
- [20] Nussenbaum B, Roland PS, Gilcrease MZ, Odell DS. Extra-articular synovial chondromatosis of the temporomandibular joint: pitfalls in diagnosis. *Arch Otolaryngol Head Neck Surg* 1999;125:1394-7.
- [21] Villacin AB, Brigham LN, Bullough PG. Primary and secondary synovial chondrometaplasia: histopathologic and clinicoradiologic differences. *Hum Path* 1979;10:439-51.
- [22] Vaira LA, Massarelli O, Deiana A, Vacca G, Dell'aversana Orabona G, Piombino P, et al. The mandibular condyle as uncommon metastatic site of neuroendocrine carcinoma: case report and review of literature. *J Oral Maxillofac Surg Med Pathol* 2017;29:314-20.
- [23] Herzog S, McAfee M. Synovial chondromatosis of the TMJ: MRI and CT findings. *AJNR Am J Neuroradiol* 1990;11:742-5.
- [24] Van Ingen JM, De Man K, Bakri I. CT diagnosis of synovial chondromatosis of the temporomandibular joint. *Br J Oral Maxillofac Surg* 1990;28:164-7.
- [25] Kahraman AS, Kahraman B, Dogan M, Firat C, Samdanci E, Celik T. Synovial chondromatosis of the temporomandibular joint: radiologic and histopathologic findings. *J Craniofac Surg* 2012;23:1211-3.
- [26] Wong WC, Cheng PW, Chan FL. MRI appearance of synovial chondromatosis in the temporomandibular joint. *Clin Radiol* 2001;56:773-82.
- [27] Lieger O, Zix J, Stauffer-Brauch EJ, Iizuka T. Synovial chondromatosis of the temporomandibular joint with cranial extension: a case report and literature review. *J Oral Maxillofac Surg* 2007;65:2073-80.
- [28] Milgram JW. Synovial osteochondromatosis: a histopathological study of thirty cases. *J Bone Joint Surg Am* 1977;59:792-801.
- [29] Gerard Y, Shall A, Ameil M. Synovial osteochondromatosis: therapeutic indications based on a histological classification. *Chirurgie* 1993;119:190-5.
- [30] Blankestijn J, Panders AK, Vermey A, Scherprier AJ. Synovial chondromatosis of the temporo-mandibular joint: report of three cases and a review of the literature. *Cancer* 1988;55:479-85.
- [31] Von Lindern JJ, Theuerkauf I, Niedenhagen B, Berge' S, Appel T, Reich RH. Synovial chondromatosis of the temporomandibular joint: clinical, diagnostic, and histomorphologic findings. *Oral Surg Oral Med Oral Pathol Oral Radiol Endod* 2002;94:31-8.
- [32] Guarda-Nardini L, Piccotti F, Ferronato G, Manfredini D. Synovial chondromatosis of the temporomandibular joint: a case description with systematic literature review. *Int J Oral Maxillofac Surg* 2010;39: 745-5.
- [33] Pau M, Bicsák A, Reinbacher KE, Feichtinger M, Kärcher H. Surgical treatment of synovial chondromatosis of the temporomandibular joint with erosion of the skull base: a case report and review of the literature. *Int J Oral Maxillofac Surg* 2014;43:600-5.
- [34] Campbell DI, De Silva RK, De Silva H, Sinon SH, Rich AM. Temporomandibular joint synovial chondromatosis with intracranial extension: a review and observations of patient observed for 4 years. *J Oral Maxillofac Surg* 2011;69:2247-52.
- [35] Testaverde L, Perrone A, Caporali L, Ermini A, Izzo L, D'Angeli I, et al. MR finding in synovial chondromatosis of the temporo-mandibular joint: our experience and review of literature. *Eur J Radiol* 2011;78:414-8.
- [36] Yokota N, Inenaga C, Tokuyama T, Nishizawa S, Miura K, Namba H. Synovial chondromatosis of the temporomandibular joint with intracranial extension. *Neuro Med Chir* 2008;48:266-70.
- [37] Dell'Aversana Orabona G, Salzano G, Iaconetta G, Piombino P, Ponzio L, Santella A, Astarita F, Solari D, Salzano FA, Califano L. Facial osteomas: fourteen cases and a review of literature. *Eur Rev Med Pharmacol Sci* 2015;19(May (10)):1796-802.
- [38] Al-Kayat A, Bramley P. A modified pre-auricular approach to the temporomandibular joint and malar arch. *Br J Oral Surg* 1979;17:91-103.